Ischemic heart disease

Dr. Hasan I. Sultan







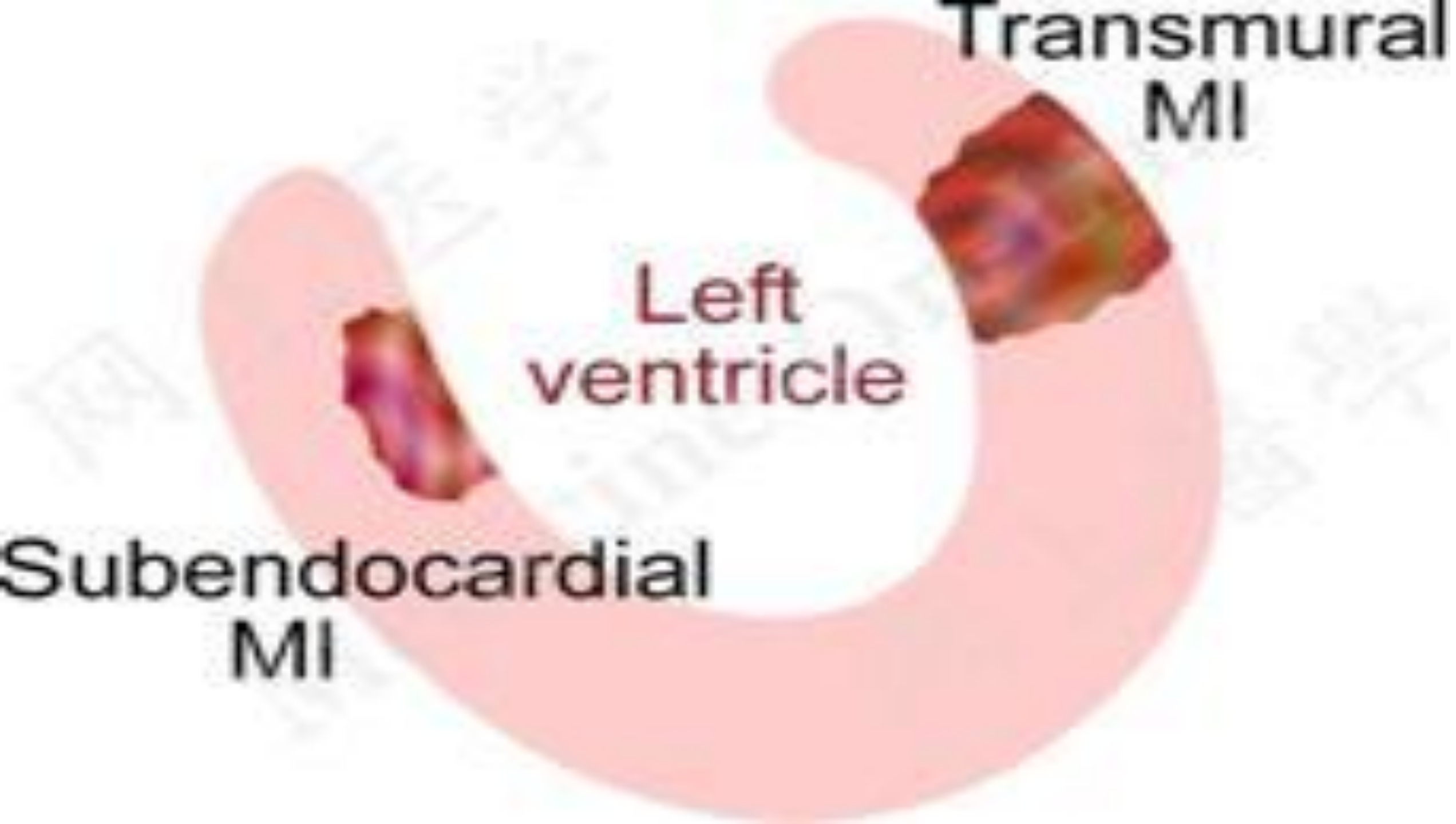

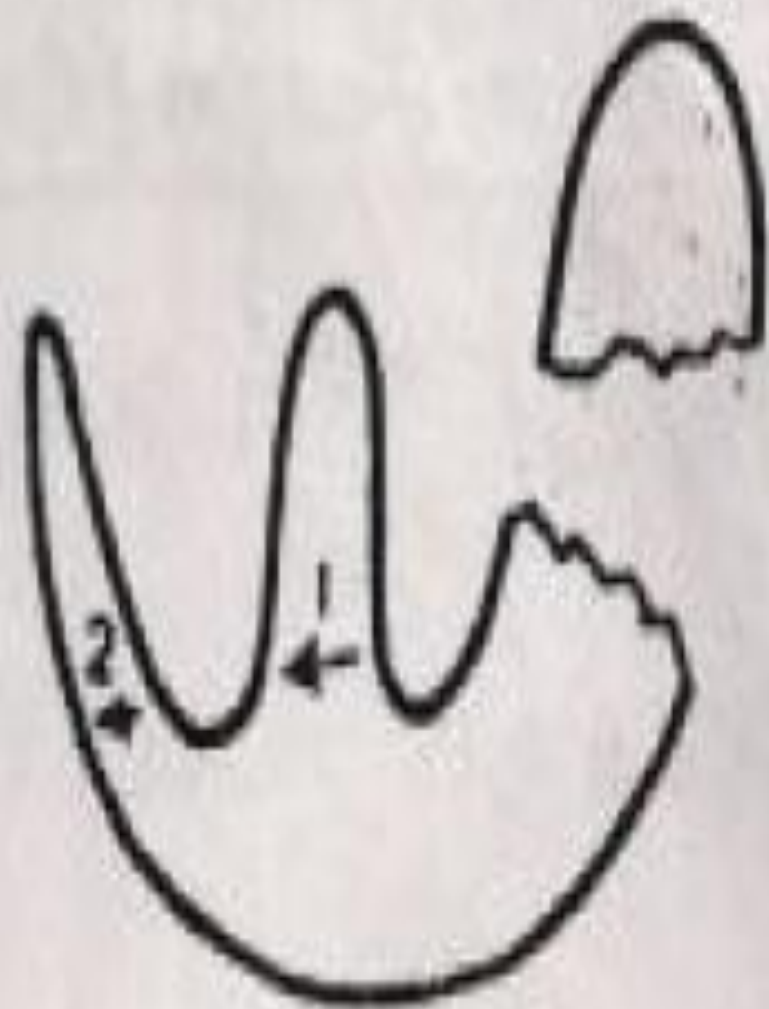

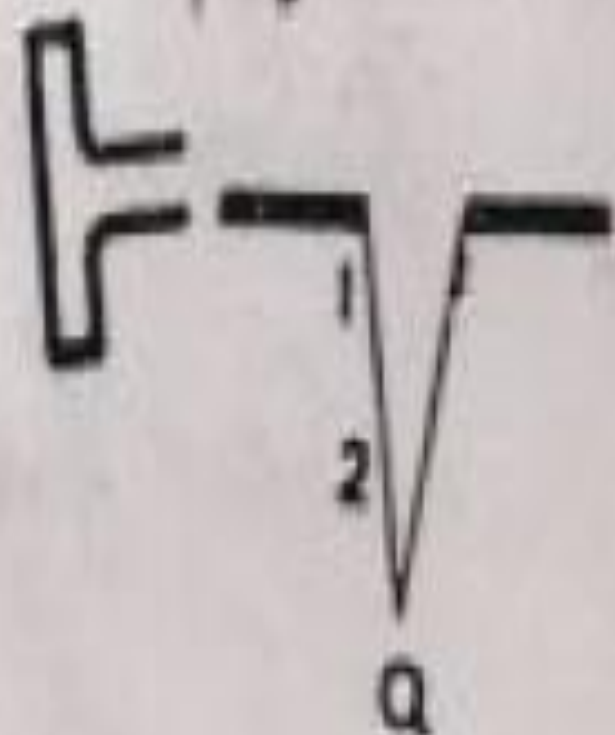

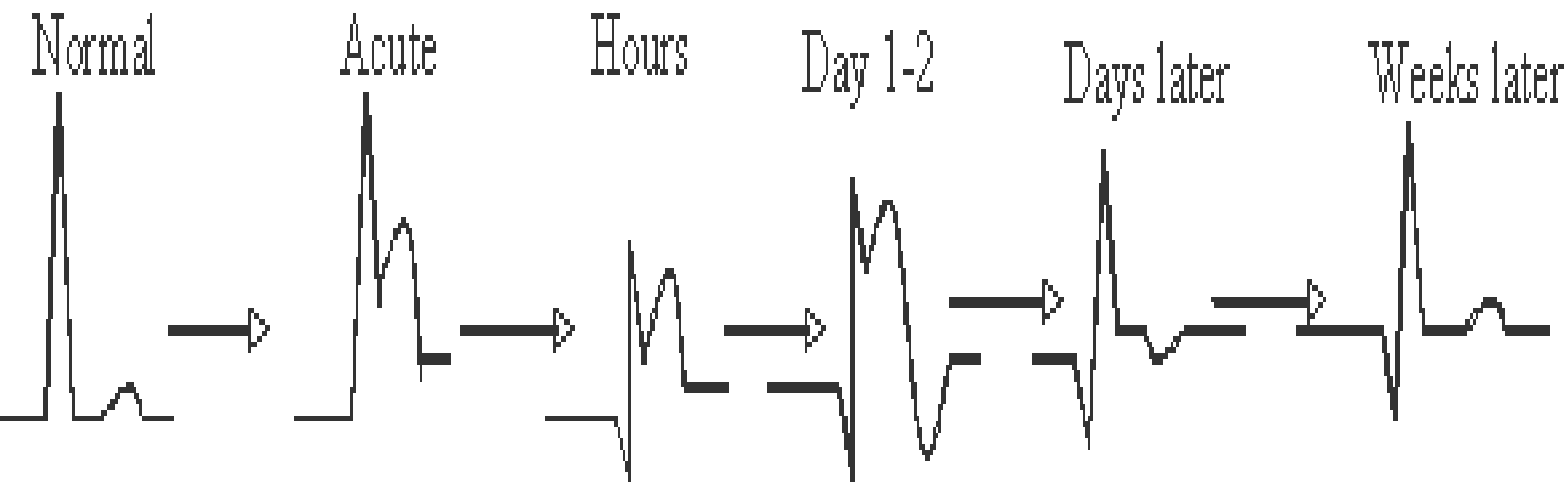

ST elevation □ ST elevation □ T wave inversion □ ST normalizes □ ST & T normal
 □ ↓ R wave □ Q wave deeper □ T wave inverted □ Q wave persists
 □ Q wave begins



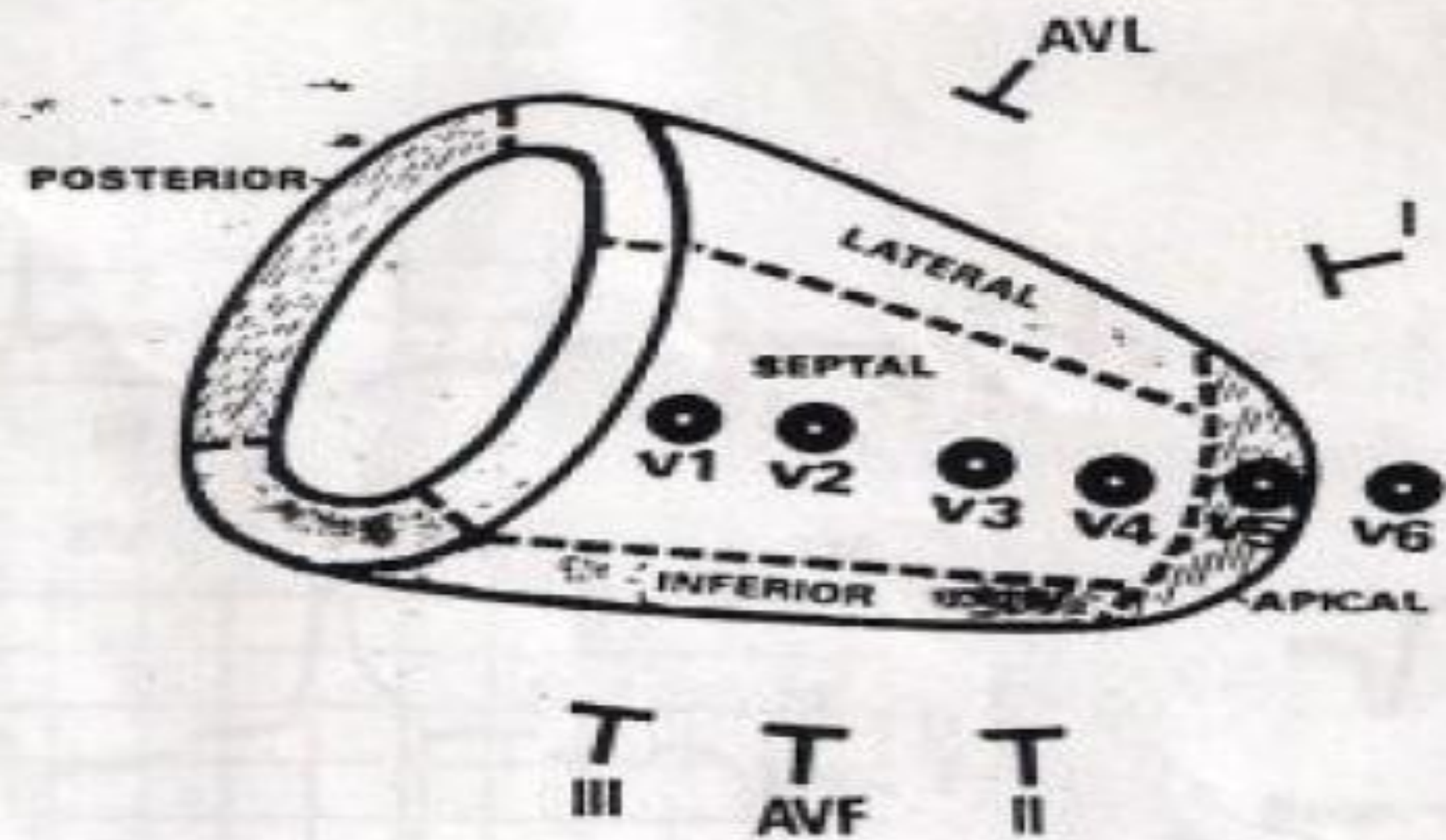

I

VR

V₁V₄

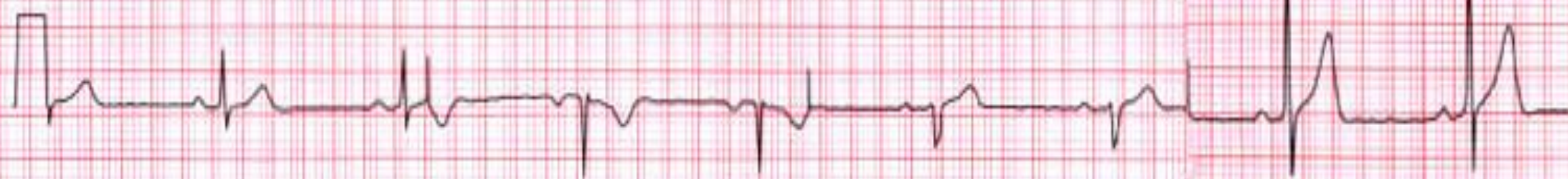

II

VL

V₂V₅

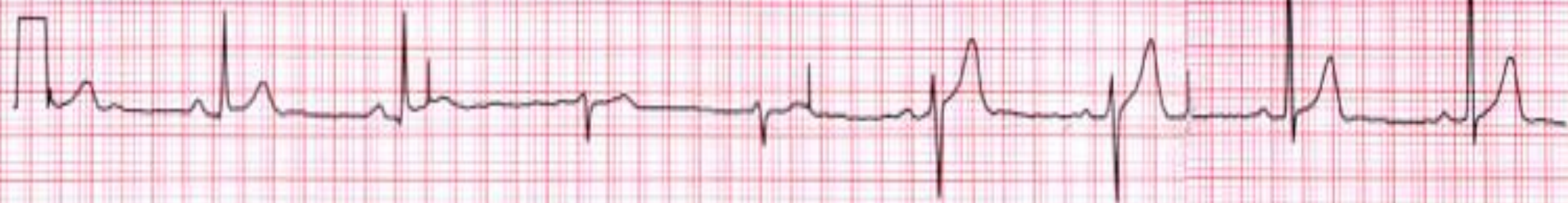

III

VF

V₃V₆











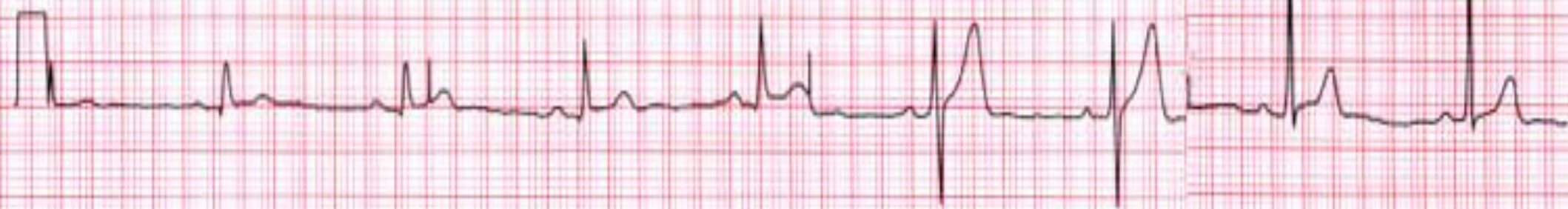

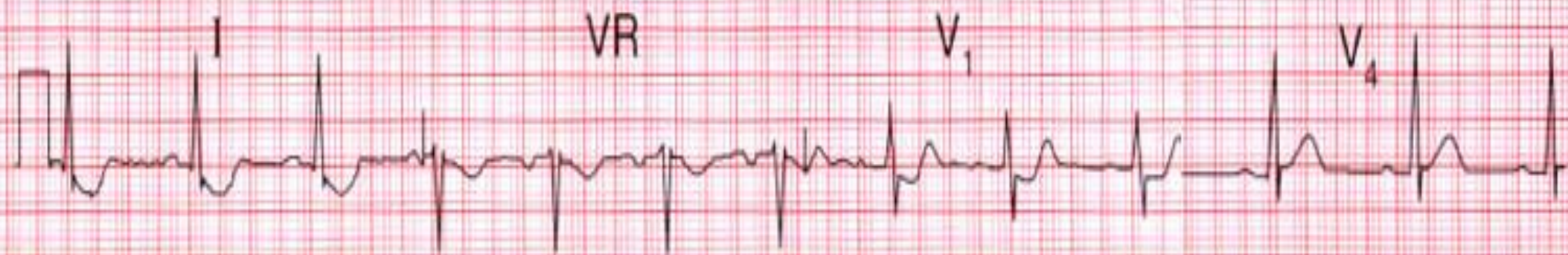

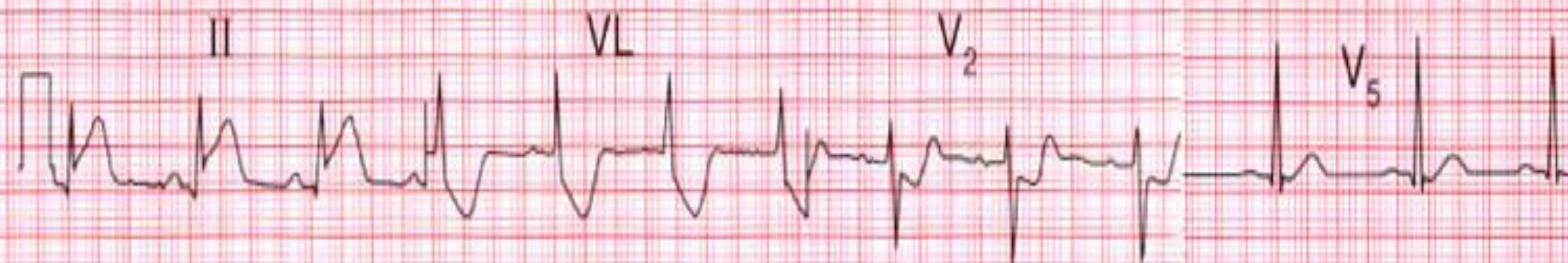

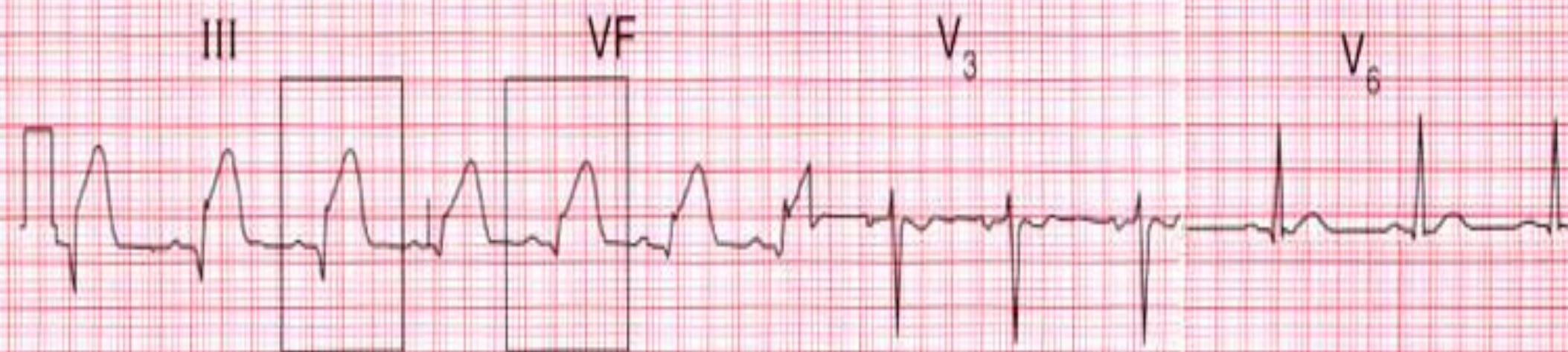

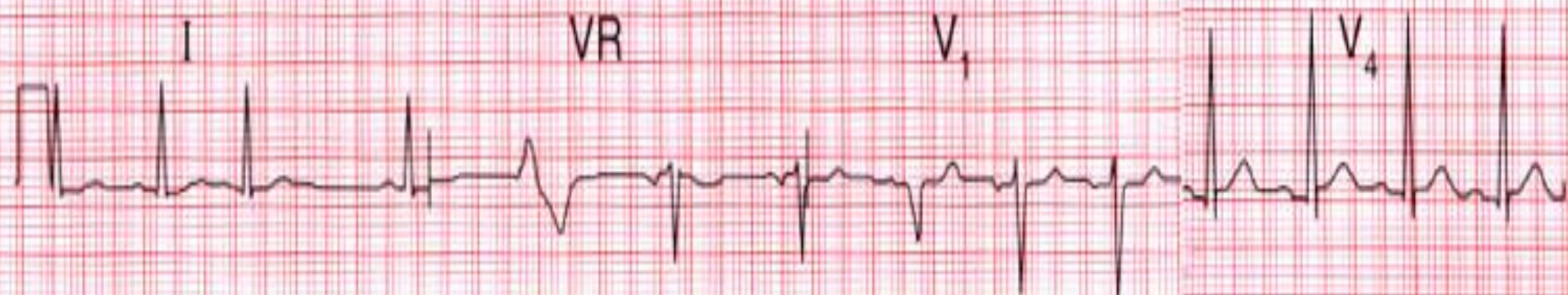

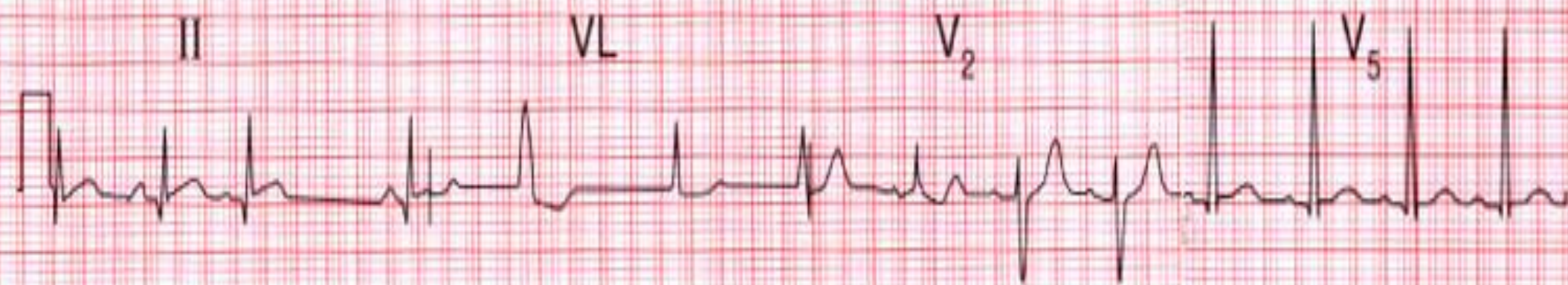

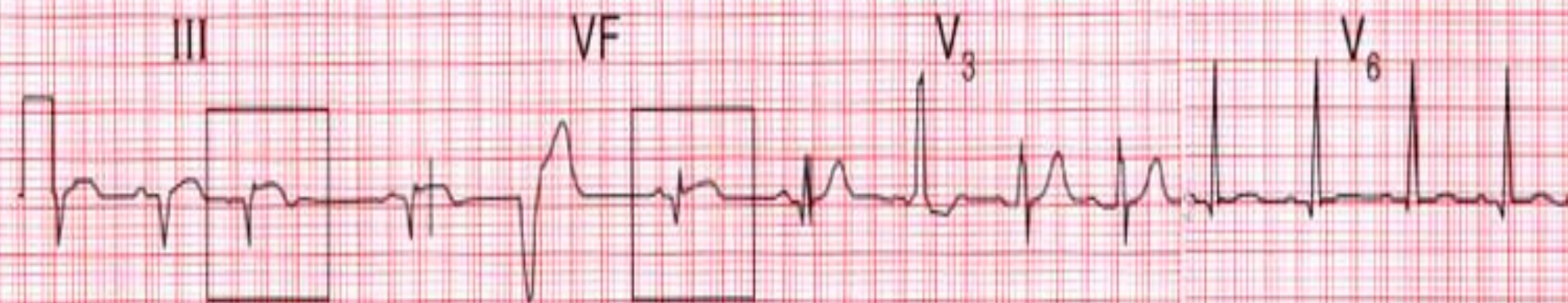

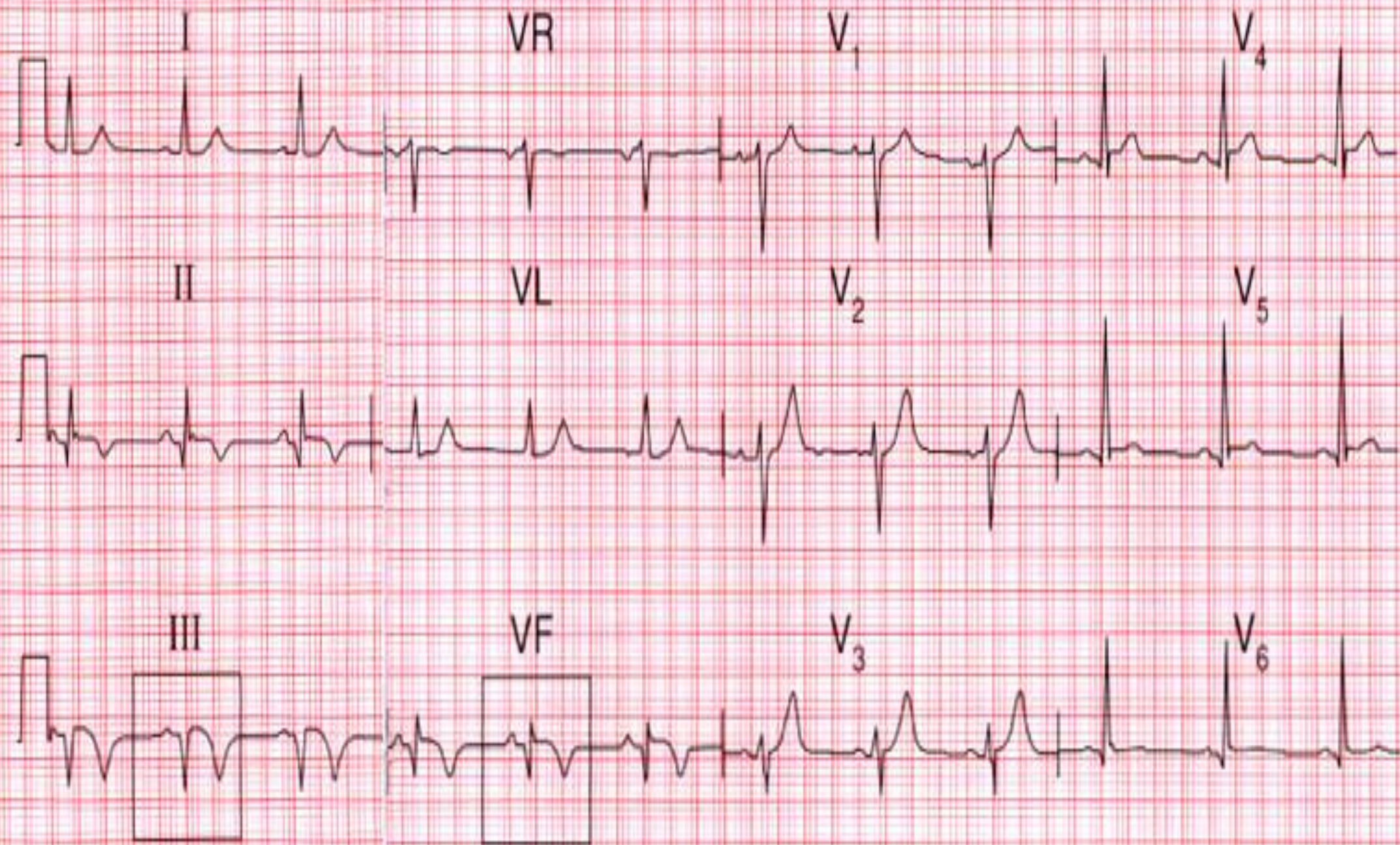

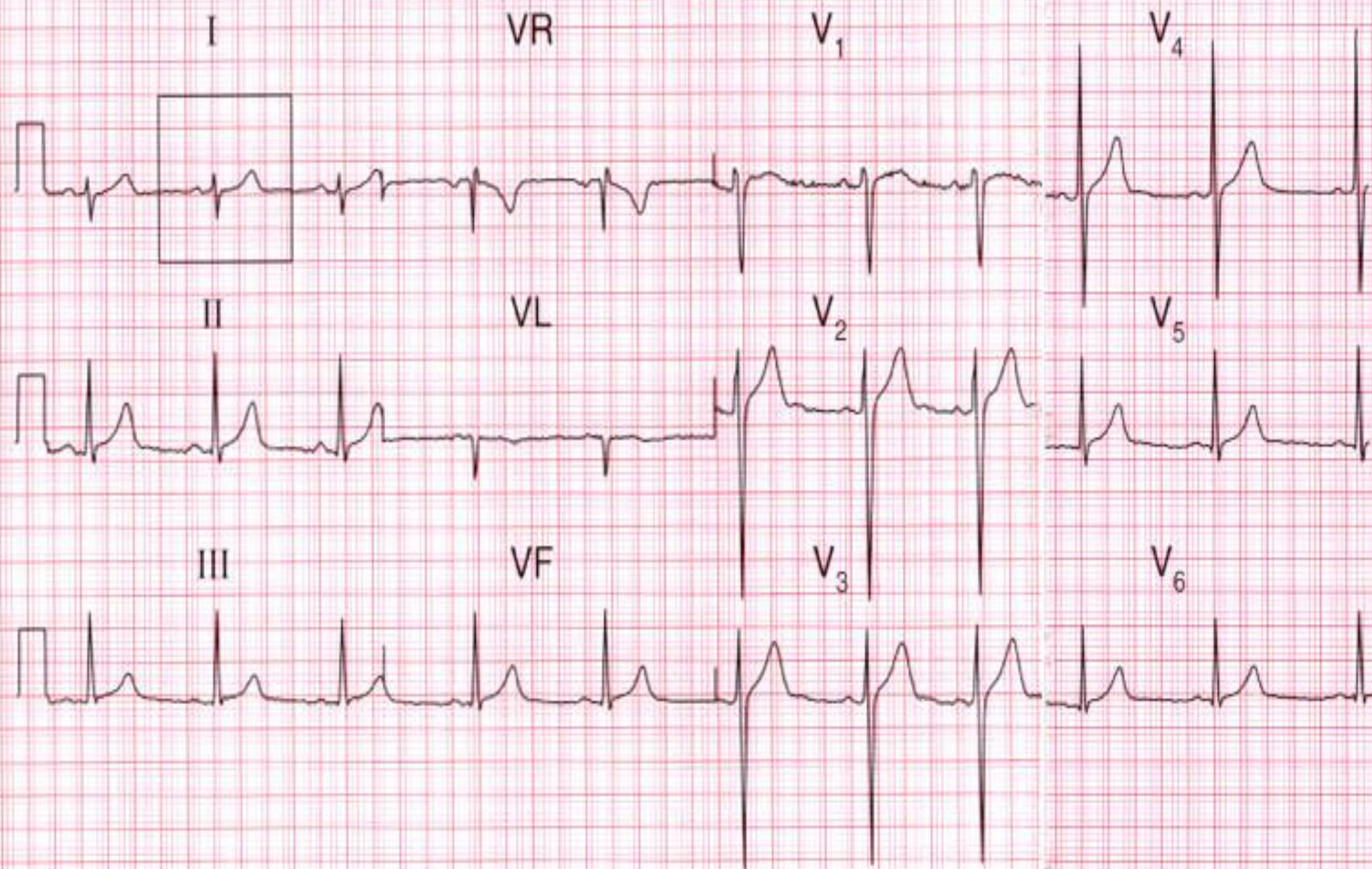

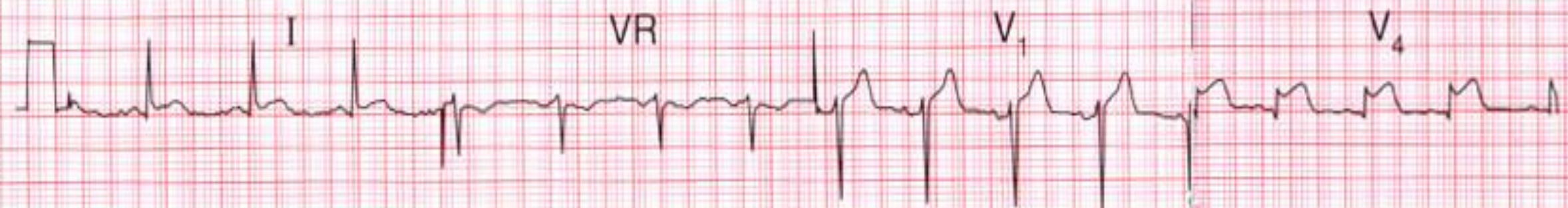

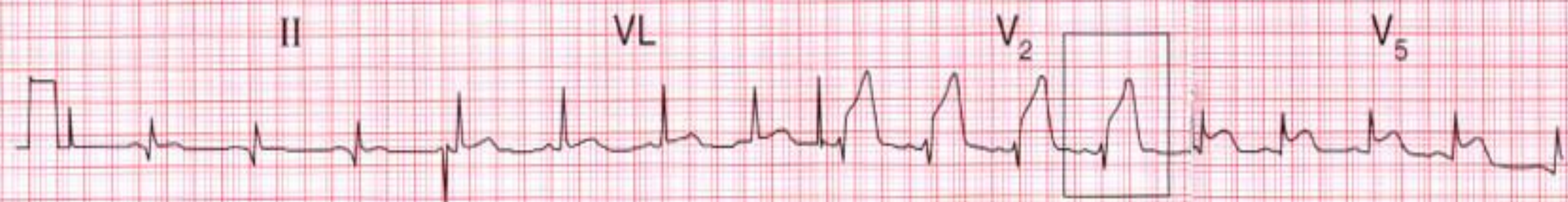

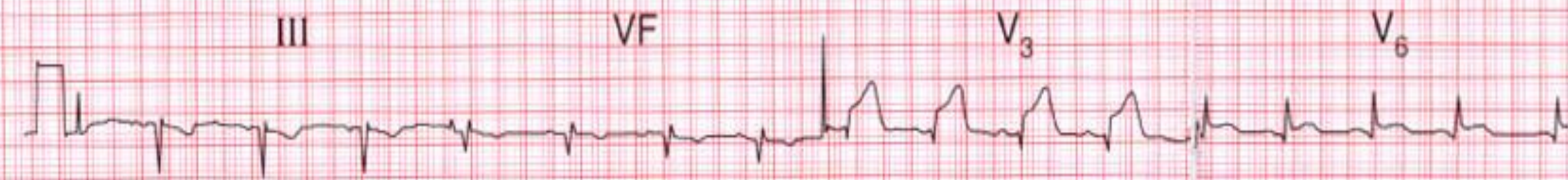

I

VR

V₁V₄

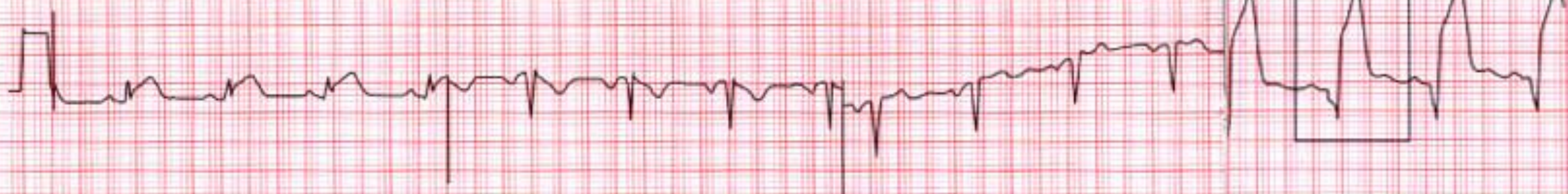

II

VL

V₂V₅

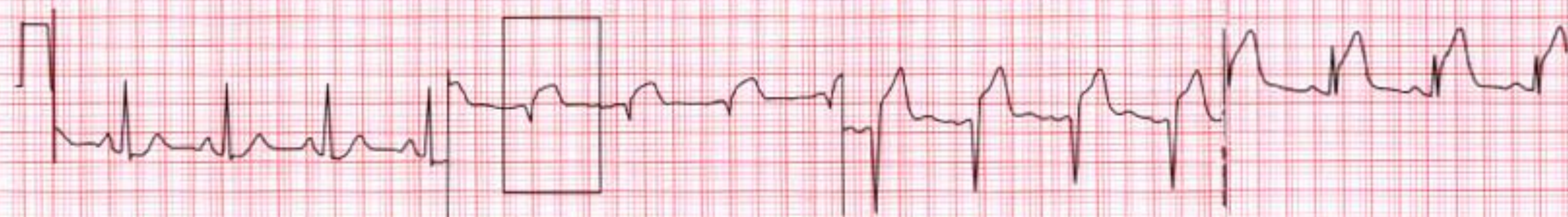

III

VF

V₃V₆





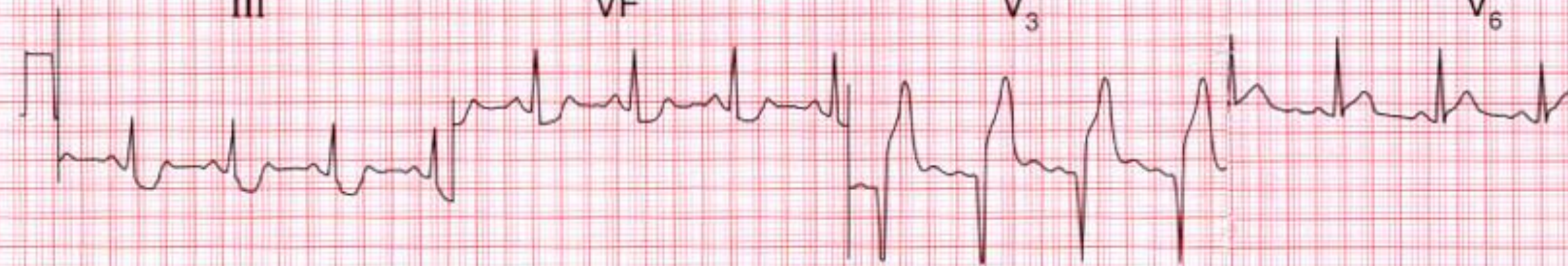

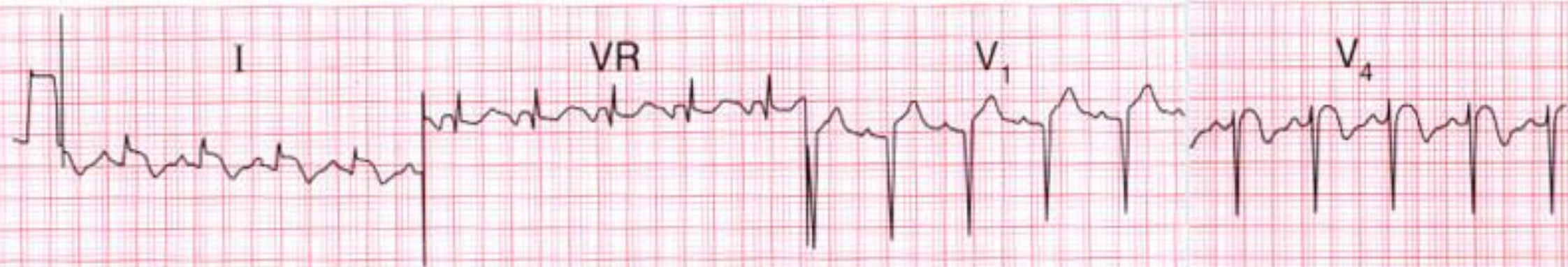

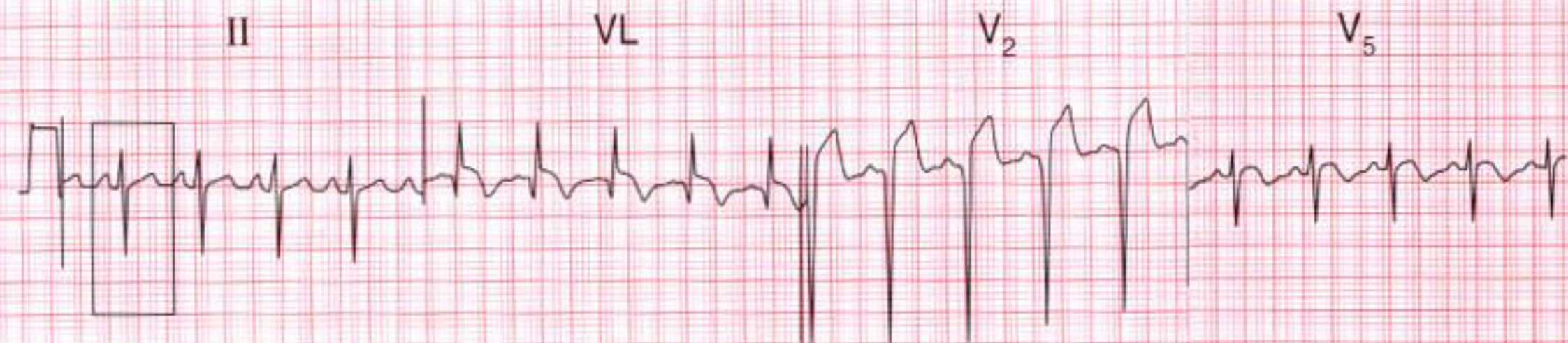

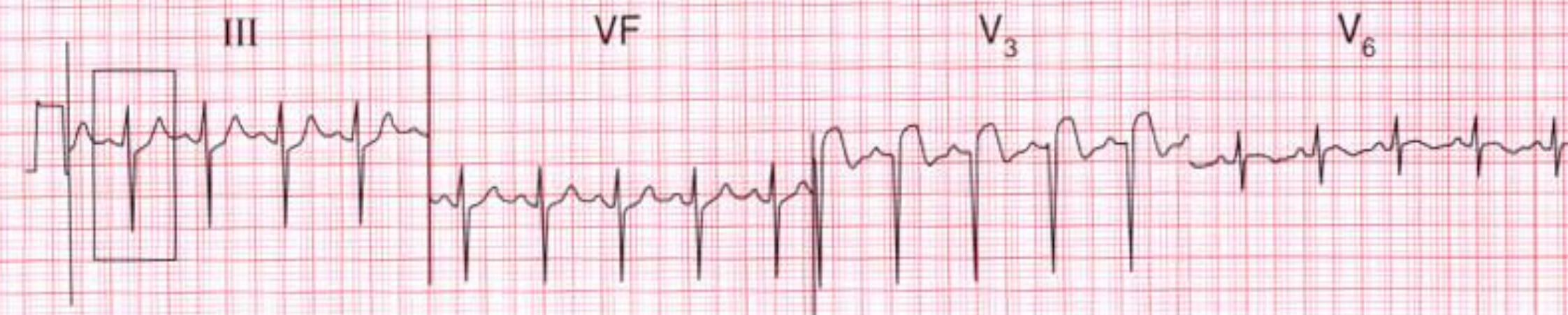

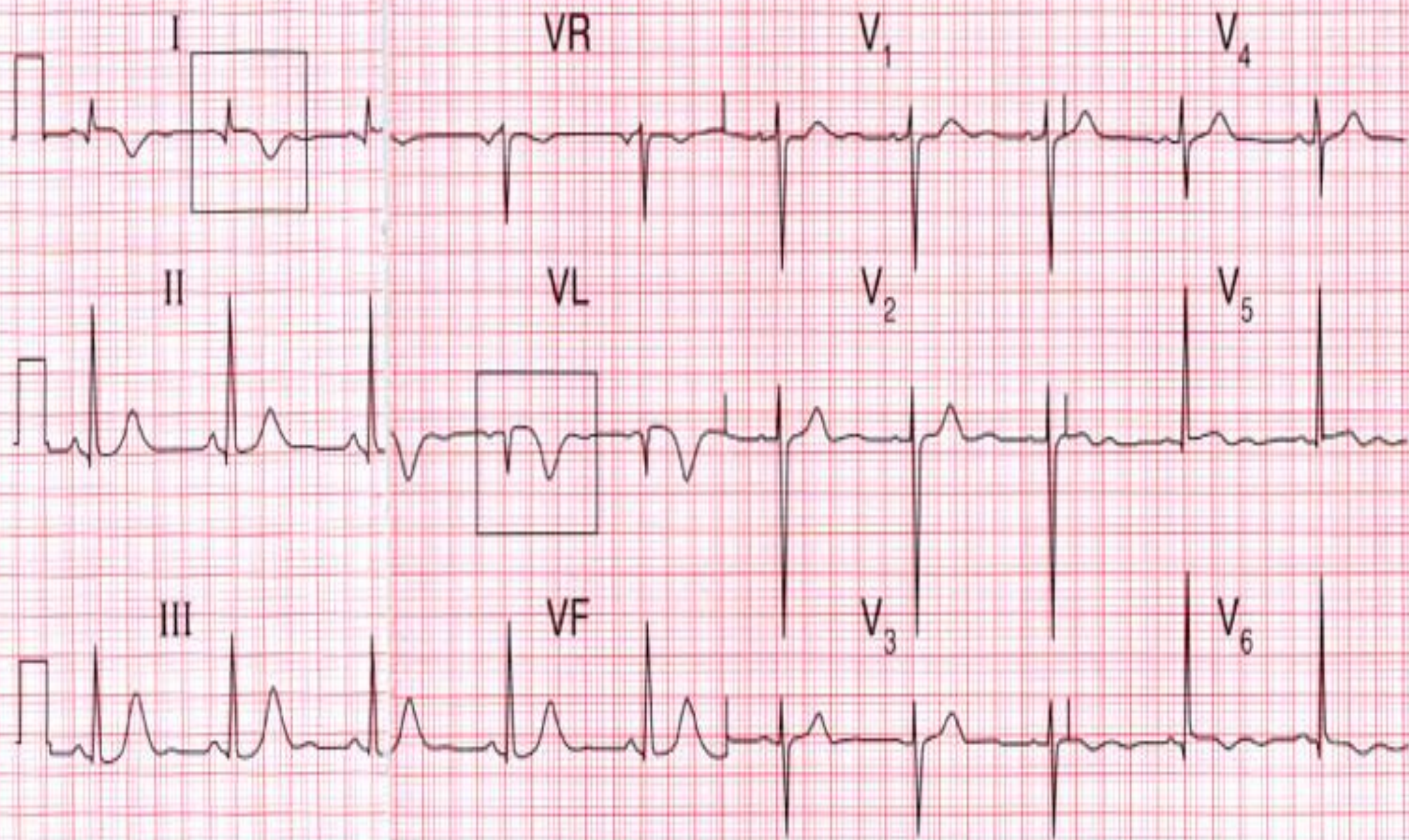

I

VR

V₁

V₄



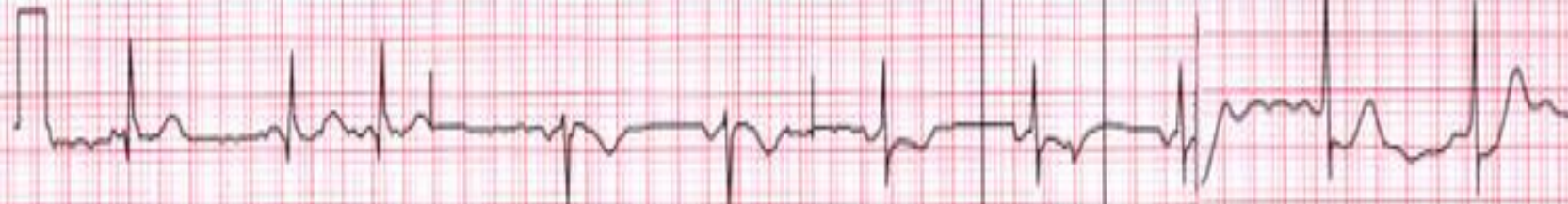

II

VL

V₂

V₅



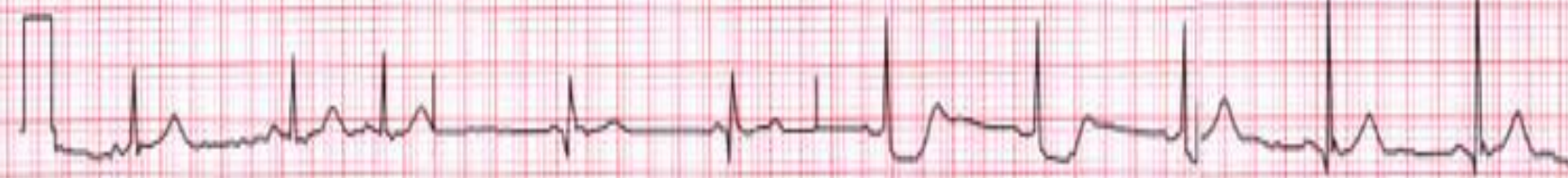

III

VF

V₃

V₆



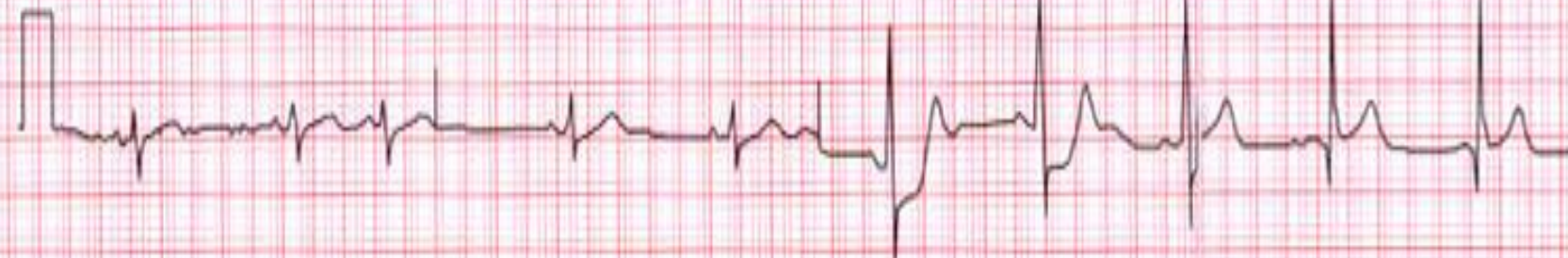

V₇

V₁₀



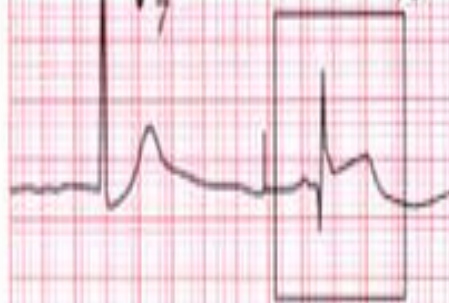

V₈

V₁₁



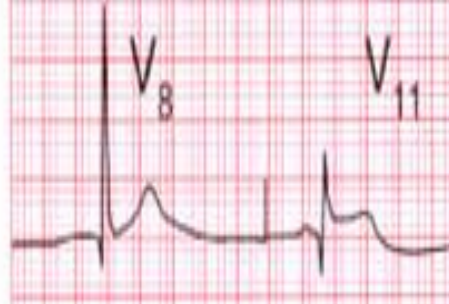

V₉

V₁₂





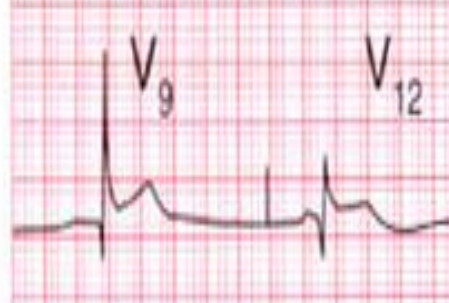

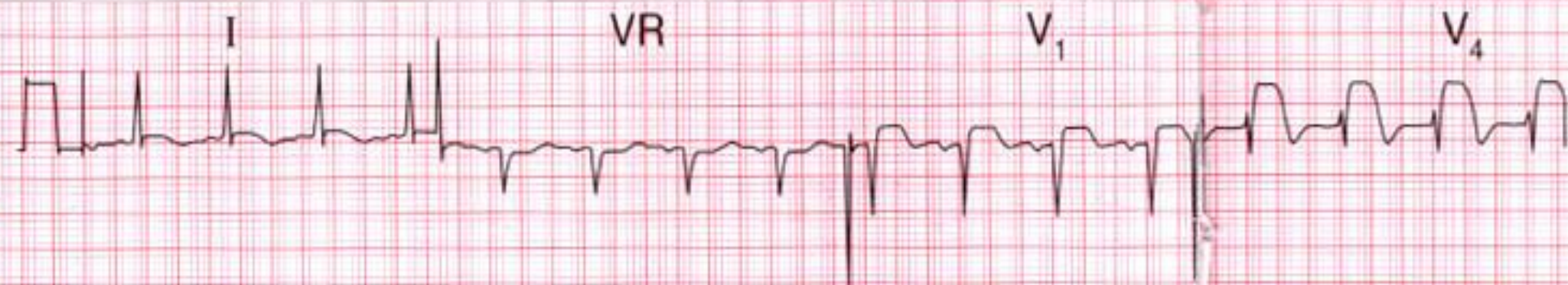

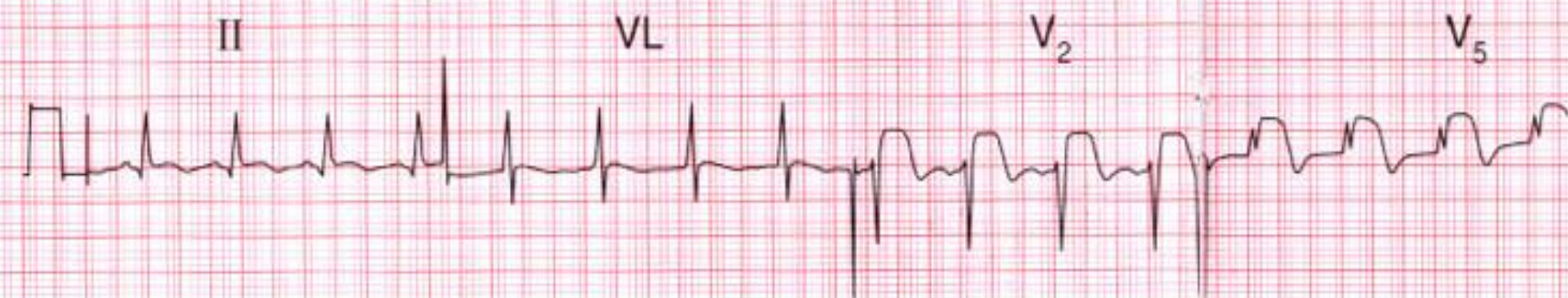

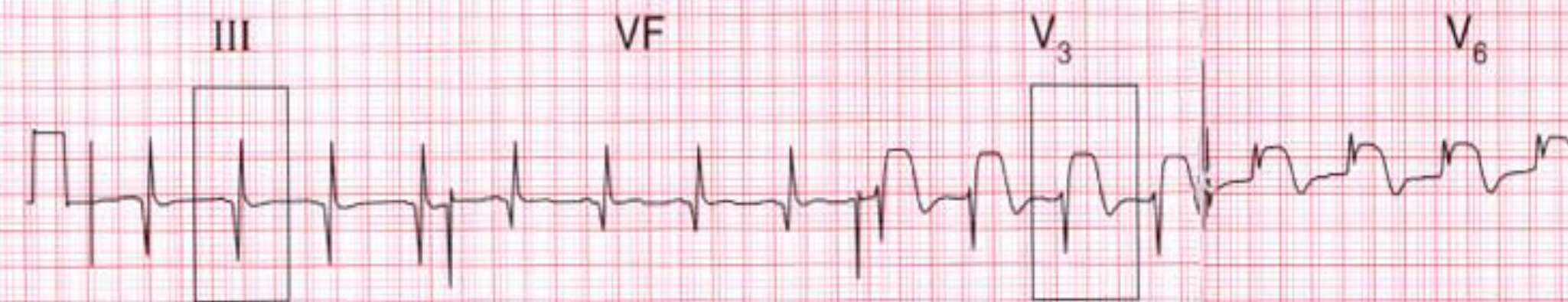

I

VR

V₁V₄

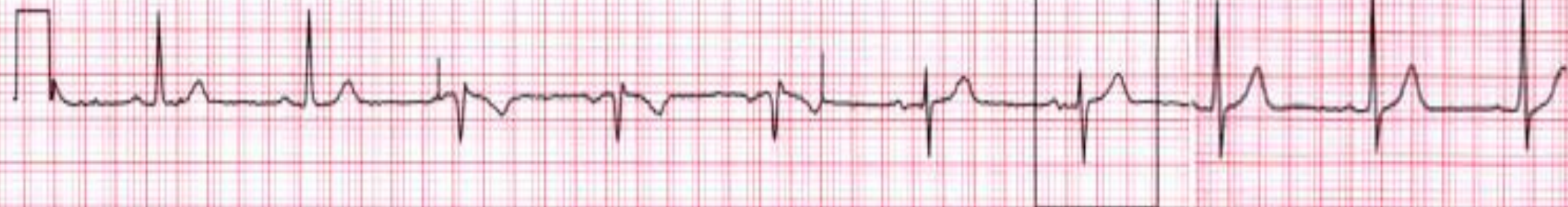

II

VL

V₂V₅

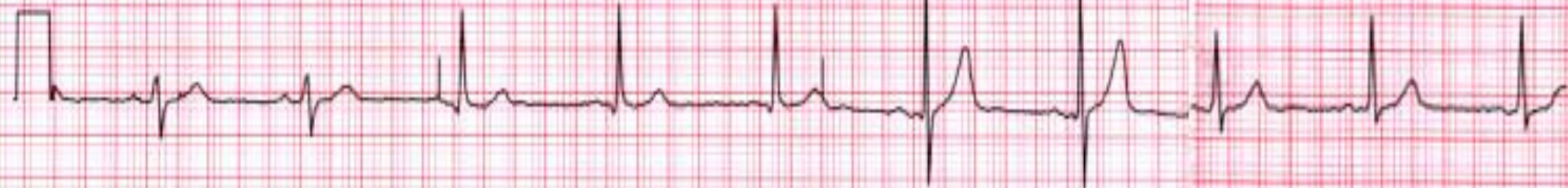

III

VF

V₃V₆

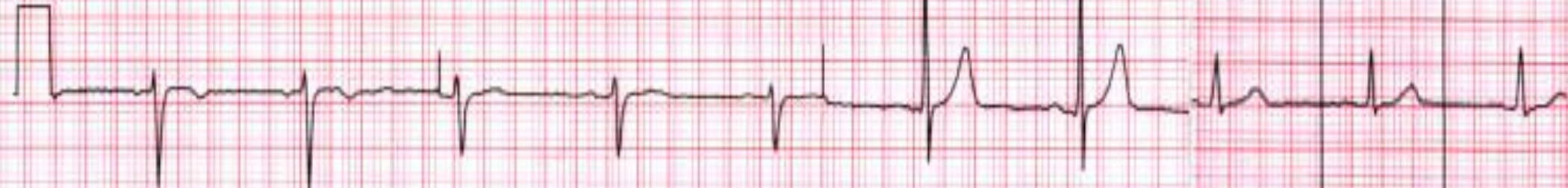

I

VR

V₁V₄

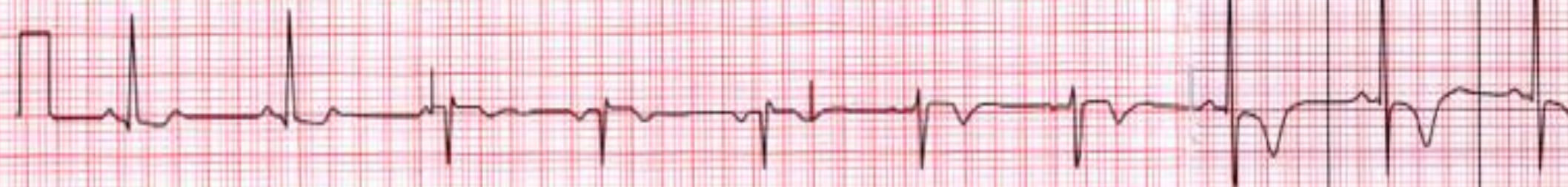

II

VL

V₂V₅

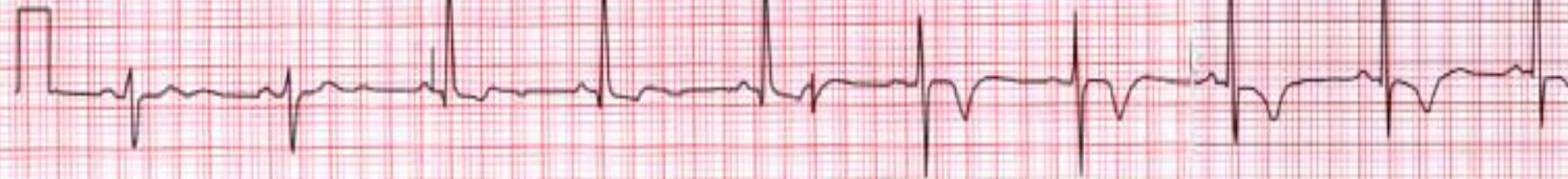

III

VF

V₃V₆







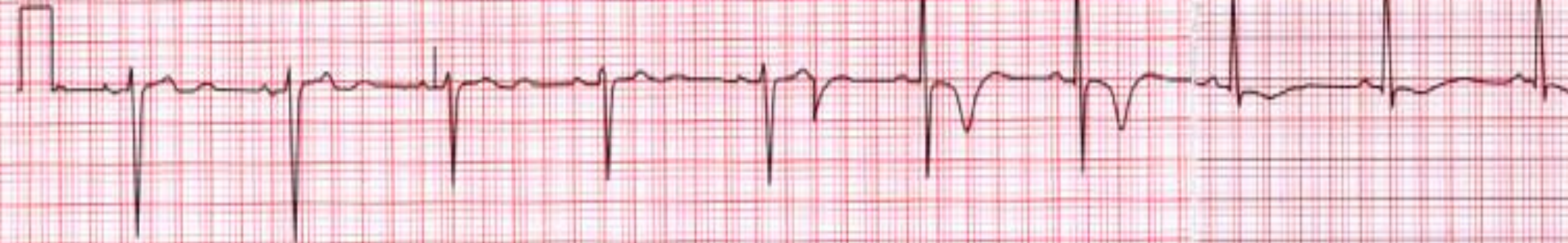

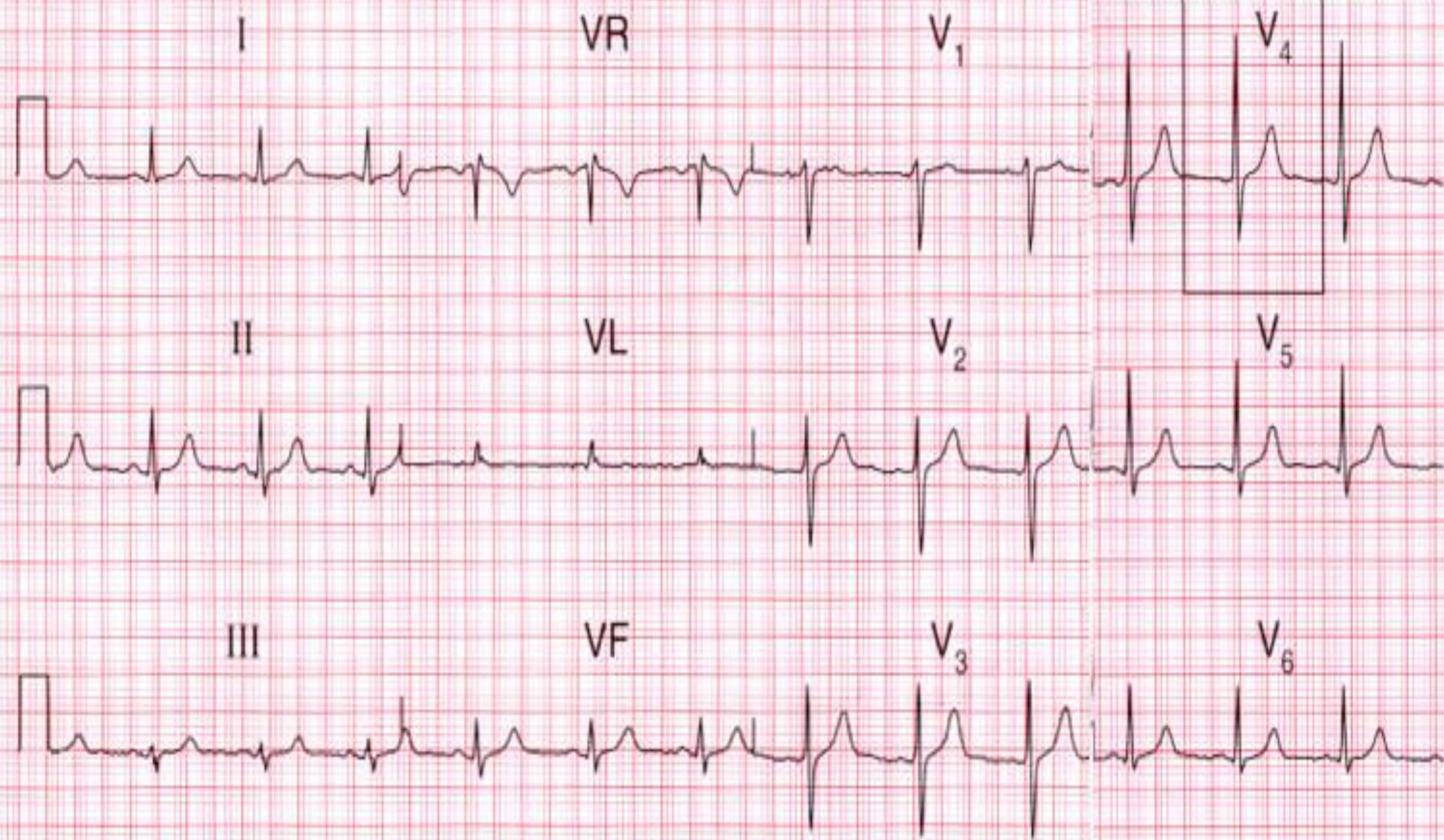

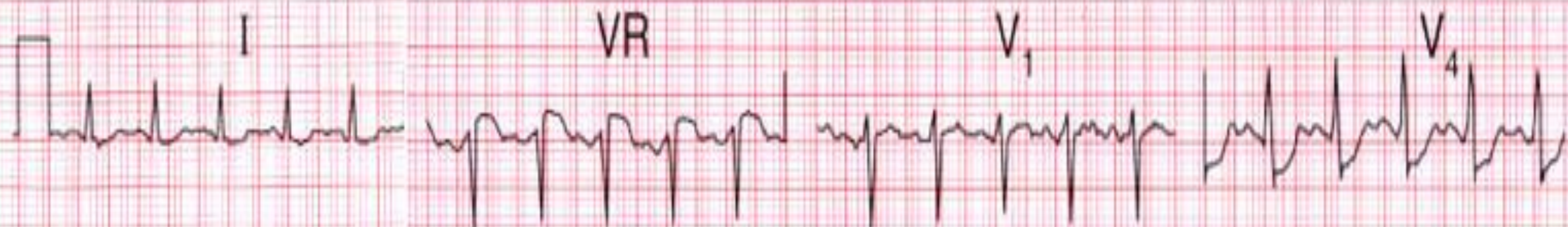

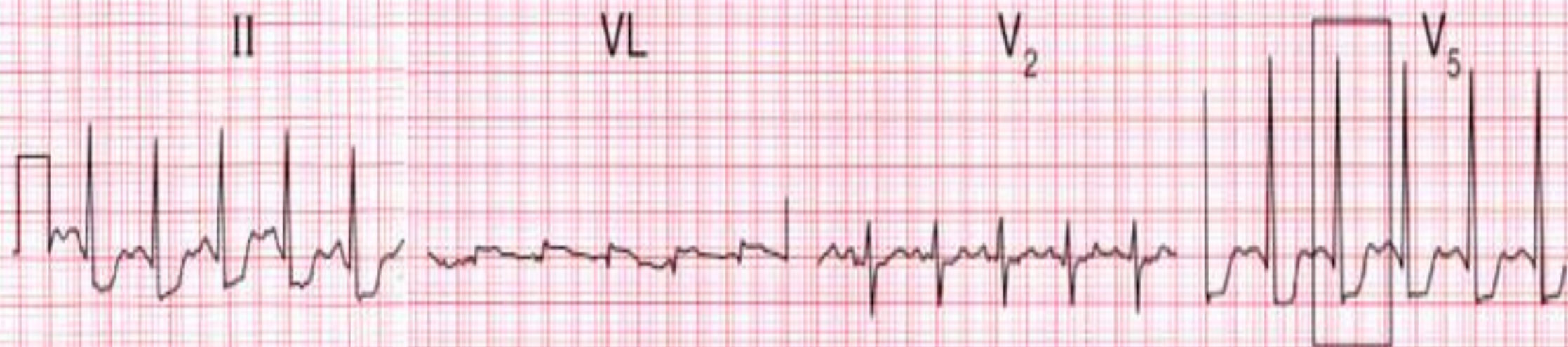

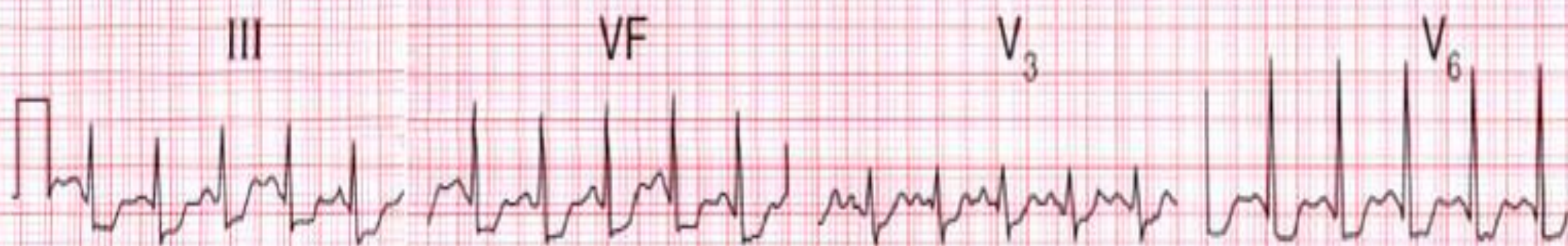

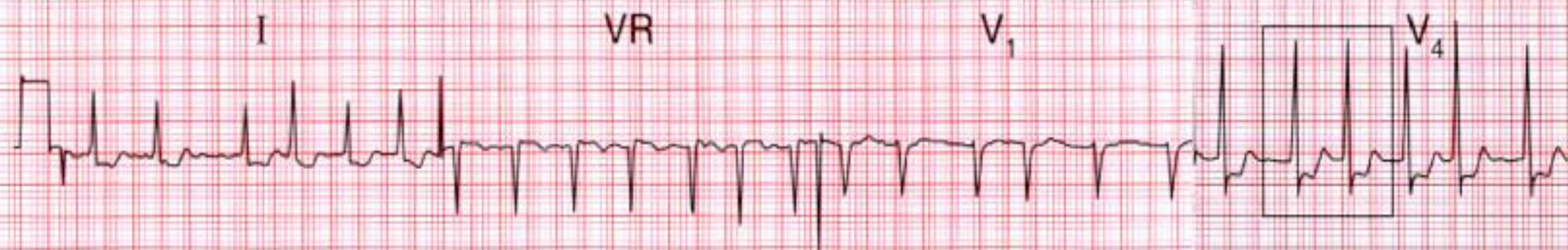

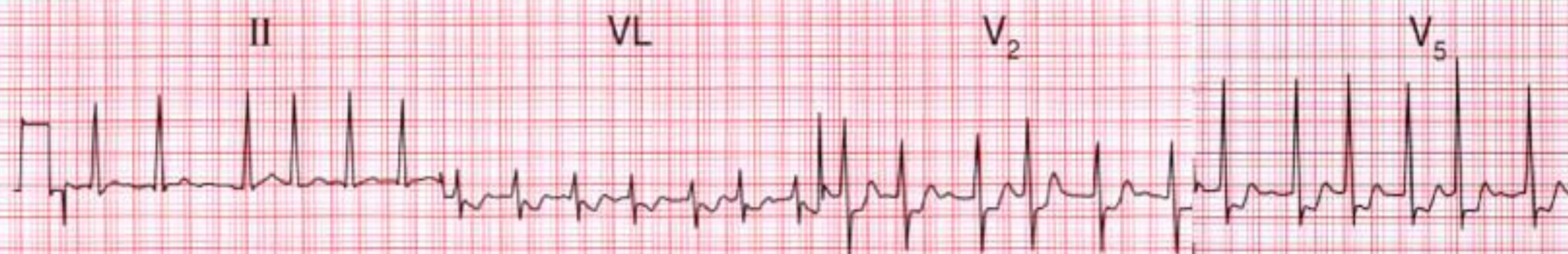

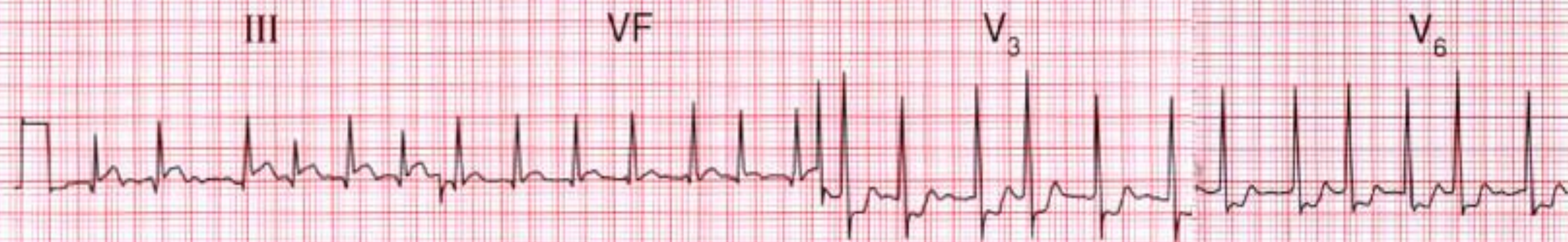

Quiz

